DR 2017

1)The pointed structure is

a- Stomach

b- antrum

c-Duodenal cap

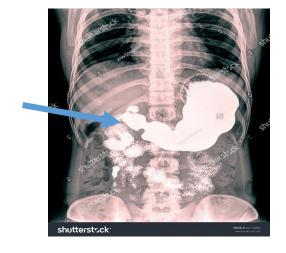

2)The pointed impression is :-

a- stomach

b- duodenal

c-renal

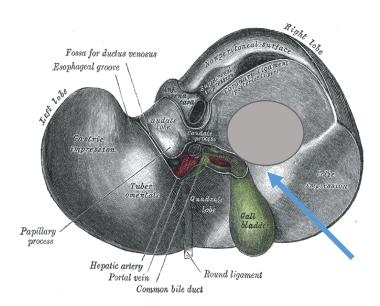

3)The pointed structure

a-portal triad b- portal vein

c-bile duct d- hepatic artery

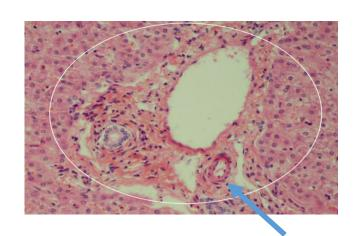

4) the pointed cells are?

a-paneth cells b-crypt of lieberkuhn

c-goblet cells

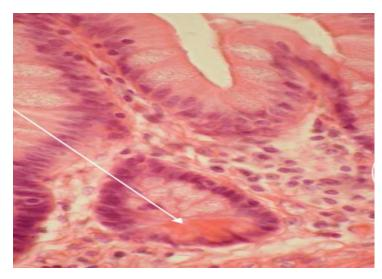

مش متذكرر الصووورة بالمرة, بس كانت صورة مباشرة وحدد العضو (histo) مش متذكرر الصووورة بالمرة, بس

6) The bacteria that produces H2S and gives red on the top and yellow on the button (don't ferment lactose and ferment glucose:-

a-shigella b-proteus

c-cholera d-none of the above

7) the Pic represents?

a-entameoba coli b-entameoba histoltica

c-giardia lamblia

8) T.C.B.S media is used with?

a-vibrio parahaemolyticus b- vibrio cholera c-shigella

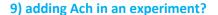

a-increases tonic contraction b-decreases tonic

c-increases phasic contraction d- b+c

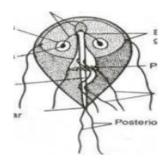

10) Right about metabolic rate?

a-co2 is used in indirect calorimetry

c-cold weather increases MR

b-MR is increased with sympathetic

11) the pointed ligament is

- a) gastrospleenic
- b) splenorenal
- c) ligament of traitz

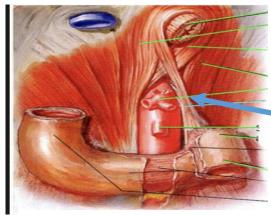

12) which of the following muscles is not inserted in the pic

a-genioglossus b-temporalis

c-medial pterygoid d-lateral pterygoid

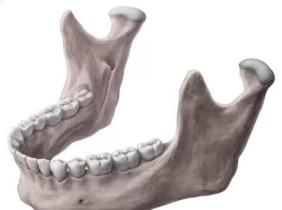

13) the pointed artery is Pic

a-celiac artery b-splenic artery

c-superior pancreaticoduodenal artery d-gastroduodenal artery

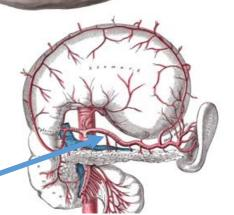

14) the following structure contains all of the following except

a-lower 6 coastal arteries b-superior epigastric artery

c-pyramidalis muscle d-inferior epigastric artery

e-iliohypogastric nerve

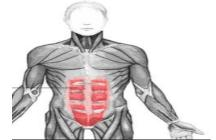

15)the following manifestation appears in

a-gastric ulcer b-crohn disease

c-ulcerative colitis

16) a 40 years old patient with hematemesis and other manifestations with this pic, what is the right diagnose?

a-atresia b- esophageal varices

c-gastric cancer d-achalasia

17) the following deposited things are?

a-proteins b-cytoskeleton

c-iron d- copper

تم ذكرها بالسؤال MALOORY HYALINE يمكن كلمة

18

ناسي شو السؤال بالزبط (الرسمة 100% اجت مع السهمين)بس كان بده شو اللي موجود بهاي المنقطة

الجواب اكيد inferior rectal artery

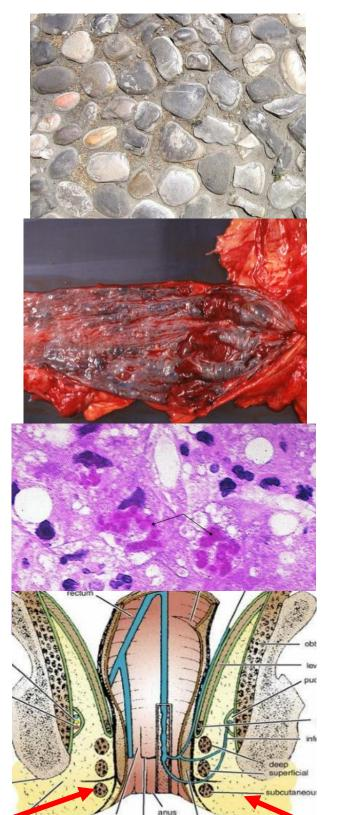

19) the type of the gland in the picture?

a-simple tubular

b-branched tubular

c-tubuloaciner coiled

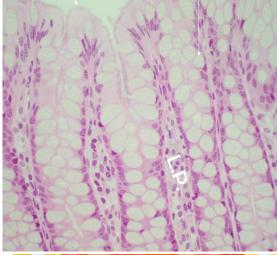

20) choose the wrong about the circled structure

a-it is part of the mid gut b-it is supplied by inferior mesenteric artery c-it has no tenia coli

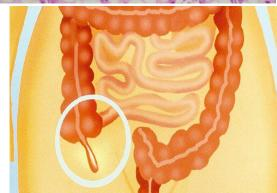

1	2	3	4	5	6	7	8	9	10
С	В	D	Α	(3)	D	С	В	Α	Α

11	12	13	14	15	16	17	18	19	20
E	Α	С	E	В	В	В	8	В	В

1)Wrong that parotid gland

a-tubulolveolar with serous demilune

2)somone with Incomtiance that can't control his defecation because problem in analrectal junction, which of the following is damaged

a-internal anal sphincter b-superficial external anal sphincter

c-deep external anal sphincter d-subcutaneous external anal sphincter

3) all of the following innervate the pharynx except

a-external laryngeal b-internal laryngeal c-glossopharyngeal nerve

4) right about starvation

a-fat is depleted fast b-protein is in the decreased phase 2-3 weeks

c-glucose is depleted slow d-MR is low after a while

5) which of the following is not Absorbed by secondary active transport at the luminal side

a-tri peptide b-fructose c-glucose d-galactose

6) very long question of someone infected by food from a restaurant with watery diarrhea and slight increase in temperature you advise him to do all the following except

a-to stay at home b-take pain reliever c-take anti body d-proper hygiene

7) norovirus do all the following except

a-cell death b-atrophy of microvilli c-villi borden d-death of enterocyte

8) clue on active replicative of HBV

a-HBcAg b- HBeAg c-lgM antii HBc d- lgG anti HBc

9) Clue on resolution of acute HBV

a- IgG anti HBc b- anti HBe IgM c-anti HBs

10) Most sensitive for HCV detection

a-HBC RNA by PCR b-DNA by TMA c- anti HCV

11)wrong about schistosomea

a-bad effects are due to eggs unlike other warms b-women are shorter and wider than men

c-it could be related to urinary diseases

12)Disease resulting in flask-shaped ulcerations in the intestine.

a-Entamoeba histolotica b-Giardia Duodenalis c-Cryptosporidium d-Ascaris Lumbricoides

13)wrong about Brucellae

a-it is obligate intracellular

b-Brucellosis may be acquired by ingestion, inhalation, mucosal or percutaneous exposure

c- it takes long time to grow in culture chronic d-sth about it starts acute then becomes chronic

14)wrong about Ascaris lumbricalis

a-humoid is needed to become infective b-transmitted by feco oral

c-has mamillated eggs d- it causes loeffler syndrome in lungs

15) which of the following is Oxidase positive and grows on CIN agar with gives ball eye appearance

a-campylobacter jejeni b-aeromonas hydrophilic c-yerisina

16)Wrong about IBD drugs

a-cortico steroids are not used to maintenance b-methotrexate is used for induction in crohns disease c-Azathiopirm is used for induction of UC

Matching 17-21

17) lactulose 18) Glucocortico 19) Anthraquenone

20)Castor oil 21) corticosteroid

a-precipitate and causes ulcers b- laxative in large intestine c- osmotic laxative d- laxative in small intestine e-peptic ulcer 22)Most potent drug for HBV a-Entacavir b-adefovir c-tenofovir d-telbivudine 23) drug of choice in Cisplatin (chemotherapy) for emesis? a- tropisetron b- domperidone c-Ondasetron 24)Anti diarrheal drug a-Loperamide b-mineral oil c-tropisetron 25) Genetic mutation associated with familial adenomatos polyposis a-beta catenin b-E cadherin c-APC gene 26) Which of the following isnt a risk factor of gall bladder cancer; a-Female b-gender c-Paristic infection d-Inflammation of liver 27) Most common malignancy of the liver a-Hepatocelular carcinoma b-metastatic tumors c-adenocarcinoma

28) Wrong about common bile duct

a-bile and pancreatic ducts are independent on each other at their opening

b-bile duct is anterior to duodenum

29) Is not associated with chronic liver disease

a-portal hypertension b-cirrhosis c-testicular hypertrophy

a-superior rectal vessels	b-internal puo	dental artery	c-pudental nerve
31) Wrong about h. Pylori - ind	creases risk of car	cinoma of the esophagus	
32) Wilson disease by cu accur	nulation is cause	d by ?	
a-increased absorption from r	enal	c-decreased absorption	from hepatic
c-decreased excretion from re	nal	d- increase absorption fro	om hepatic
33) one of the following condi	tions isnt associa	ted with finger clubbing	
a-pneumonia	d-bronchas		
34)a person with transplant be	one marrow, one	of the complication	
a- Veno-occlusive disease	b- Peliosis H	epatis	
35) Thrombotic occlusion caus	ed by all except		
a-cardiac failure	b-pregnancy	c-oral contrace	eptive d-malignancy
36) Wrong abut diss space of I	nepatocyte		
that hepatocyte has direct con	nection with bloo	d	
37) Ascities with behavior cha	nge in child		
a-cooper or Wilson	b-hemochror	matin	
38) all of the following are pos	sterior to rectum	except	
a-median sacral b-inte	ernal iliac vein	c-sympathetic trur	ık d-sacral plexus
39) Chronic gastritis is caused	by		

c-a+b

b-NSAID

30)not involved in pudental canal:-

a-h pylori

40) AN NS5A non structural drug that is used in hepatitis C

a-boceprevir b-sofosbuvit c- Ombitasvir

41) which of the following is not between Mylohyoid and hyoglossus?

a-hypoglussal nerve b-nerve to mylohyoid

42)lower part of anal canal is from (embryology)?

a-endoderm b-proectoderm c-urorectal septum

43) fibrosis of the hepatic duct and cholestasis, whats is most likely in the blood test?

a- alkaline phosphatase

44) A woman with Inflammatory bowel disease and hepatitis like symptoms with no viral load, whats elevated in her blood

a- Antimitochondrial antibodies b-antinuclear cytoplasmic antibodies

c-anti pyruvate dehydrogenase

45) What is not likely to be felt during rectal examination

A)Vas difference b)Cancer nodule in the Peritoneum

c)Prostate d)A stone in the ureter

46)wrong about inferior mesenteric artery:- that its branches are posterior to ureter

47) Which of the following is not affected in portal hypertension

a)left gastric b)splenic vein c-epigastric veins

48)wrong ABOUT IVC

a-right renal artery is anterior to IVC b-left renal vein crosses anterior of aorta

c-IVC is formed by two common iliac veins in front of common iliac arteries

49) Wrong about esophagus deformation

a-the most common from is proximal atresia and distal fistula c-it can cause oligohydration

b-is can cause pneumonia

d-it can cause renal agenesis

50)wrong about sigmoid colon

Parasympathetic from vagus

51) Worng about coils rotation?

both rotation of the coils happens after sth EMBRYO ssth like that (sorry)

1	2	3	4	5	6	7	8	9	10	11	12	13	14	15	16	17
\odot	С	b	D	а	b	b	b	С	а	b	а	С	а	b	C	C

18	19	20	21	22	23	24	25	26	27	28	29	30	31	32	33	34
а	b	d	Ε	а	С	а	С	С	b	b	С	а	0	d	Maybe c	а

35	36	37	38	39	40	41	42	43	44	45	46	47	48	49	50	51
а	(i)	а	В	С	С	b	b	()	b	b	()	b	а	С	()	©

سؤال 28 كان مضحك والجوابين بزيطوا بس الدكتور اعتمد الخيار بي مش متأكدين 100% من بقية اجابات خصوصا الباثو بس الاسئلة وافكارها كلهم اجوا الباثو كان تفجير

ادعووووا لصااحب الملف